I.C.LERCHER DIAGNOSTIC Systems

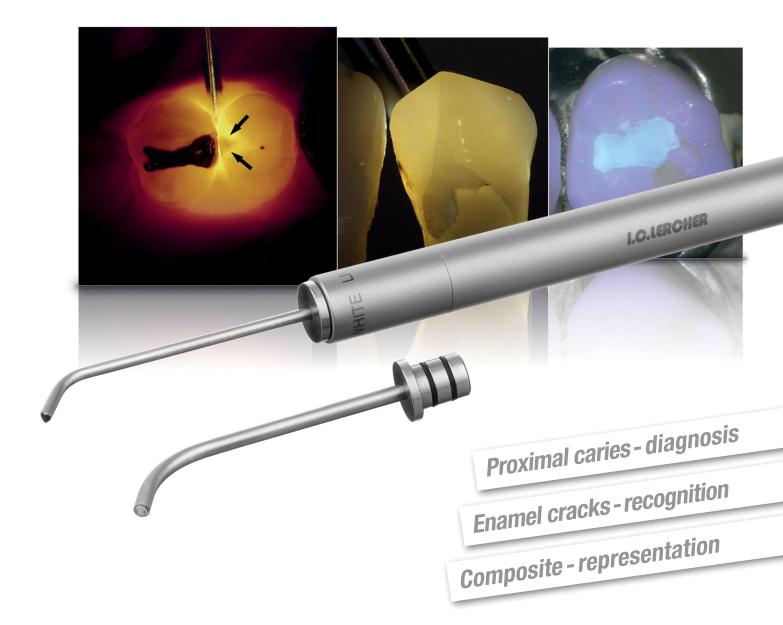

Cariesdiagnostic and Composite representation

with one system

Diagnostic set "Göttingen" for the cariesdiagnostic

The "Göttingen" cold-light probe with specially polished surface was developed for the early detection of approximal caries. Clinical studies have shown that more than twice as many carious defects can be detected with the help of transillumination compared to normal probes and mirrors. It has also been proven that fibre optics reveal more dental caries than X-ray examinations, as demonstrated by studies of Prof. Dr. Pieper.

The "Göttingen" diagnostic set consisting of:

- · Handle made of high quality stainless steel
- · Interchangeable unit with WHITE-LED
- · a Göttingen diagnostic probe (sterilizable)
- · a standard diagnostic probe (sterilizable) · Interchangeable unit with UV-LED (optional)





Diagnostic probe based on WHITE-LED and UV-LED

The handle of the device has been improved: an interchangeable attachment set now allows easy switching between WHITE LED and UV LED.

The new UV-LED light attachment allows composite material to be made visible. This technology exposes undesirable material residues when placing and removing composite fillings.

Diagnostic probe "Goettingen" with a special grind for early detection of proximal caries



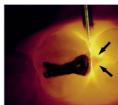

Diagnostik probe "Göttingen"

proximal caries

Diagnostic probe "Standard" for detection of enamel cracks, root canals and surface screening



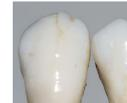

Diagnostik probe "Standard"

View with surgical lamp

Diagnostic set with UV-LED attachment and "Standard" diagnostic probe for residues of composite to make visible (Function exclusively with fluorescent composite materials).

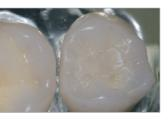

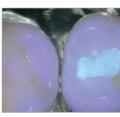

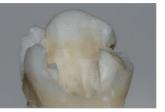

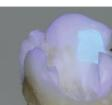

Consideration with surgical lamp

Surgical lamp and UV-LED

The NEW diagnostic set with change essay



















View with diagnostic probe







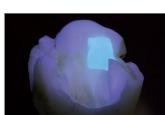



Without surgical lamp with UV-LED



I.C.LERCHER light probe for diagnosing dental caries (fibre-optic trans-illumination)

Introduction

Fibre-optic trans-illumination (FOTI) of the hard tooth structure using a light probe was introduced three decades ago for the purpose of detecting tooth decay. Since then, there has been controversy over its value, and in particular, the issue of whether trans-illumination is capable of replacing radiographic diagnosis.

In fact, fibre-optic trans-illumination by light probe is a radiation-free, fast and inexpensive addition to clinical examination. The combination of all information obtained through visual examination, FOTI and x-ray imaging enhances the diagnosis of approximal carious lesions. The monitoring of caries during regular check-ups is significantly facilitated through the use of the cold light diagnostic probe.

Incipient lesions are readily visible and the progression of such lesions is also easy to identify. Trans-illumination can be used to detect infractions or help locate root canals (where no surgical microscope is available). It also shows up plaque and dental calculus for the purpose of preventive dental care. In paediatric dentistry, trans-illumination is a useful alternative if the child is not yet ready to tolerate intraoral imaging procedures.

The technology

Light probes with large light-emitting apertures can easily result in irradiation and false negative results. In response to this problem, light sources were developed with small light-emitting apertures and tapered, wedge-shaped fibre-optic tips (Göttingen model, Pieper and Schurade); they are capable of detecting three times as many approximal lesions than is the case with mirror and dental loupe. Regular dental caries checks using bitewing radiography (every two years) complement the six-monthly clinical examination with FOTI.

How it works

Switch off the surgical light. Ideally, the examination should be performed after a scale and polish procedure to rule out deposits due to plaque and calculus. After air drying the teeth, place the light source at the start of the interdental space and move it slightly back and forth. Viewed from the occlusal, an approximal carious lesion appears in the lateral tooth region as a stationary dark zone (shadow) within the trans-illuminated tooth due to the modified refraction index of the demineralised carious tooth substance. The extent of the dentine caries can often be gauged on the basis of the orange "halo" next to the dark zone.

Clinical example

Potential approximal caries on the mesial of tooth 35. Fibre-optic trans-illumination shows an obvious shadow, and the bitewing radiograph clearly shows the spread of dentine caries, indicating the necessity for treatment to conserve the tooth.

Case study context:

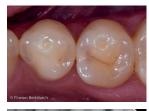

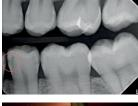

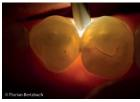

2. Fallbeispiel:

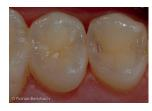

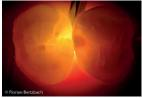

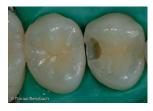



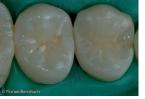

Completed composite filling 14 od

Result

Calculus, plaque, enamel fissures and shadows from metal fillings on the adjacent tooth (amalgam, gold) as well as enamel hypoplasia can give false positive results. However, with a bit of experience in using the light source it is possible to correctly evaluate these results. By changing the angle of illumination and shifting the position of the light source towards the mouth these manifestations can be differentiated from carious lesions.

It is important to make sure that the batteries of the cold light diagnostic probe are charged and to change them in good time to prevent light loss.

X-ray diagnosis: 35 C3 mes

35 mesial

suspected

approximal caries

Trans-illumination: 35 mesial D3, occlusal C1, 34 distal C1

14 distal suspected

approximal caries

Trans-illumination:

14 distal, the dark

while the red halo

aives an indication

of the spread of the

shadow shows the enamel lesion.

dentine caries

The newly developed interchangeable attachment set with UV light helps to detect composite residue e.g. following removal of orthodontic braces, because the packings in composite fillings fluoresce. Even existing non-carious composite and ceramic fillings can be better identified using UV trans-illumination.

Authors: ZÄ Sabine Bertzbach / DDr. Manfred Zeisler / Doz. DDr. Ivano Bilder: Dr. Florian Bertzbach

Recommended by:

Prof. Dr. Pieper, Uni Marburg Prof. Dr. Kunzelmann, Uni München DDr. Manfred Zeisler, Innsbruck Doz. DDr. Ivano Moschèn, Bozen ZÄ Sabine Bertzbach Dr. Florian Bertzbach

Heinrich-Fahr-Straße 1 D-78333 Stockach Telefon +49 (0) 7771 - 914628-0 Telefax +49 (0) 7771 - 914628-11